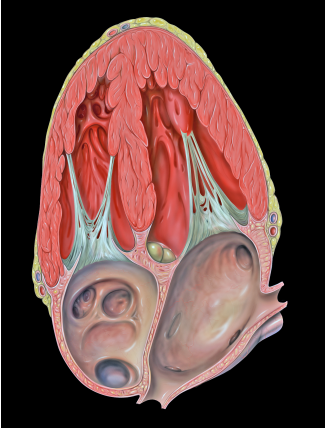
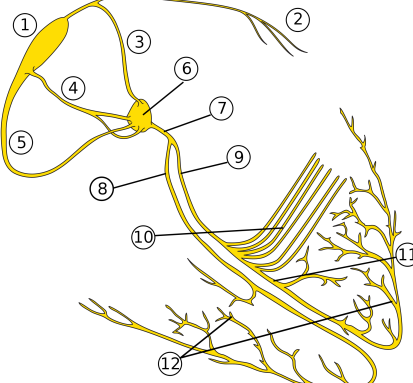
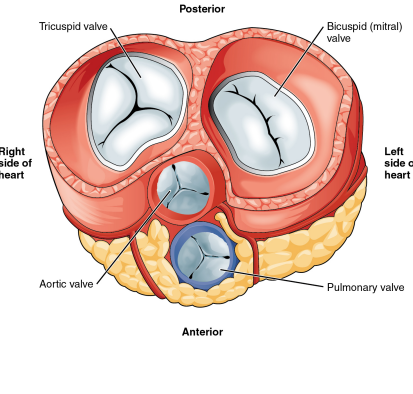
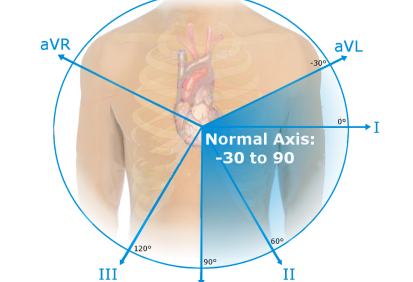
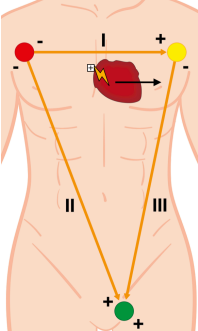
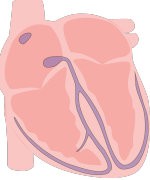
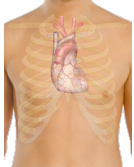


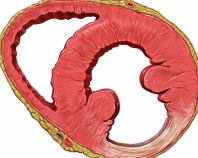
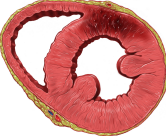
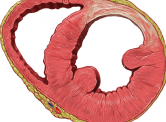

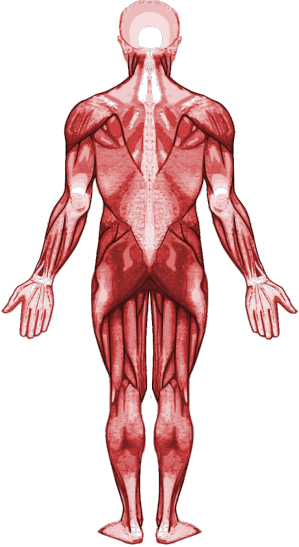



Image/video	Reference	Alterations
	<p>Authors: Patrick J. Lynch, medical illustrator; C. Carl Jaffe, MD, cardiologist, used with permission</p>	<p>None</p>
	<p>File available from: https://commons.wikimedia.org/wiki/File:ConductionsystemoftheheartwithoutHeart.svg</p>	<p>Colours Changed to match site theme</p>
	<p>Author: OpenStax College, with permission</p> <p>Image available from their website: http://cnx.org/content/col11496/1.6/</p>	<p>Labels removed</p>
	<p>Author: Nicholas Patchett, used with permission</p>	

Image/video	Reference	Alterations
	<p>Author: University of Aberdeen Medical illustration department, used with permission</p>	<p>Arrow added to heart</p>
	<p>Author: videezy.com, used with permission</p>	<p>NOTE: this is a background video not a static image</p>
	<p>Author: U Bhalraam , used with permission</p>	
	<p>Author: Mikael Häggström, used with permission.</p>	<p>None</p>
	<p>Author: Mikael Häggström, used with permission.</p>	<p>1. Images spilt into two</p>
	<p>Author: Dr JanaOfficial, used with permission</p>	
	<p>Authors: Patrick J. Lynch, medical illustrator; C. Carl Jaffe, MD, cardiologist, used with permission</p>	
	<p>Authors: Patrick J. Lynch, medical illustrator; C. Carl Jaffe, MD, cardiologist, used with permission</p>	
	<p>Authors: Patrick J. Lynch, medical illustrator; C. Carl Jaffe, MD, cardiologist, used with permission</p>	

Image/video	Reference	Alterations
	<p>Authors: Patrick J. Lynch, medical illustrator; C. Carl Jaffe, MD, cardiologist, used with permission</p>	
	<p>Author: Termininja Used under Creative Commons Attribution-Share Alike 3.0 Unported license.</p>	
	<p>Author: sciencephoto.com Used under Creative Commons Attribution-Share Alike 3.0 Unported license.</p>	<p>Image flipped and other graphics added</p>
<p>Video Music</p>	<p>Smooth Jazz Night by Audionautix (creative commons 4.0)</p>	
<p>Short animation of pericardial effusion</p>	<p>Author: osmosis.org (Used under creative commons 4.0 licence)</p>	